THE ROLE OF SALPINGOSCOPY IN TUBAL FACTOR OF INFERTILITY

El-Gharib MN; Anamouri M and *Sabri, MY

From Departments of Obstetrics & Gynaecology, Faculty of Medicine, Tanta University, and *El-Mataria Teaching Hospital

ABSTRACT

Objective: To evaluate the role of the salpingoscope in the prediction of reproductive outcome in cases of female infertility and to correlate these findings with salpingographic and laparoscopic findings.

Design: Prospective study.

Setting: Tanta University Hospitals and El-Mataria Teaching Hospital.

Patients: The study was carried out on 30 women during the reproductive age; 17 were primary infertile amd 13 were secondary infertile.

Intervention: All the patients were subjected to history taking, physical examination, HSG, laparoscopy and salpingoscopy under general anesthesia.

Outcome measures: Pregnancy occurred in 56.7% of cases reported as salpingoscopically normal and in 33.3% of cases found to be abnormal salpingoscopically and treated.

Results: There was a discrepancy between findings detected by HSG and those found by laparoscopy. Laparoscopy examination revealed that pelvic and peritubal abnormalities were also found in 13.56% of cases diagnosed normal by HSG. We also found a discrepancy between salpingoscopic and salpingographic findings. Fifty five Fallopian tubes were considered normal by HSG; 11 of these tubes (18.6%) were proved by salpingoscopy to have intratubal pathology. This study demonstrated that there is also discrepancy between findings at laparoscopy and those of salpingoscopy when both were done at the same setting as 71.2% of the studied tubes were considered laparoscopically free of tubal pathology, 20% of them were proved salpingoscopically to have intratubal pathology.

Conclusion: Both laparoscopy and salpingoscopy are complementary procedures and their combination should be a standard part of the investigations.

Key words: Salpingoscopy, tubal infertility, laparoscopy.

INTRODUCTION

Tubal factor in infertility accounts for approximately 30-50% of cases of female infertility⁽¹⁾. The commonest causes of tubal factors in infertility include infectious and non-infectious causes. The infectious causes may not be originated in the female reproductive system or originated in the female reproductive system (as obstetrical). The non infectious causes include endometriosis, myomatosis and agenesis⁽²⁾. There are 4 diagnostic techniques that are used to explore the tubal factor in the infertile patient. techniques These are: hysterosalpingography, sonohysterography, Laparoscopy and salpingoscopy⁽³⁾.

Intraluminal tubal endoscopy may be performed through the transvaginal route (falloposcopy) or by the transabdominal (salpingoscopy) approach^(4,5).

The aim of this work was to evaluate the role of the salpingoscope in the prediction of reproductive outcome in cases of female infertility and to correlate these findings with salpingographic and laparoscopic findings.

MATERIALS & METHODS

This study was conducted upon patients attending the outpatient clinics of the Obstetrics and Gynecology Department, Tanta University Hospital, and El-Mataria Teaching Hospital complaining of infertility whether primary or secondary during the period from June 2002 until June 2005.

The study group consisted of 30 patients who were selected from 77 patients with history of primary infertility in 17 cases and secondary infertility in 13 cases. For each patient included in this study the following was carried out: history taking clinical examinations and routine blood examination. Investigations required for infertility work up, namely: semen analysis, pelvic U/S and HSG, and hormonal profile were done when required.

Patients with bilateral hysterosalpingographic abnormalities or abnormal semen analysis were excluded from this study.

All patients were subjected to laparoscopy and salpingoscopy under general anesthesia. Also, hysteroscopy was done in some patients when required.

All the procedures had been done during the proliferative phase of the menstrual cycle to exclude current pregnancy and to minimize bleeding at operative laparoscopy or salpingoscopy.

The observed salpingoscopic findings were tabulated according to Brosens classification of tubal mucosal lesions⁽⁶⁾.

RESULTS

The 30 patients in the study represent 59 Fallopian tubes for examination as one case had only one tube siene the other one was removed after ectopic tubal pregnancy (tables I-V).

The age of the patients ranged from 20 and 38 years with a mena of 31.33±4.96 years.

The mean duration of infertility was 4.83±2.21 years with a range of 2-11 years.

Seventeen cases (56.6%) were primary infertile while 13 cases (43.3%) were secondary infertile.

All patients in the study were evaluated by HSG. Hysterosalpingographic evaluation of the Fallopian tubes revealed that 56 tubes (94.92%) were patent.

DISCUSSION

The importance of tubal obstruction as a major cause of infertility was recognized by Burns⁽⁷⁾. Since that time a number of methods of demonstrating tubal patency have been described. These include transcervical insufflation with gas, injection of radio-opaque or echogenic contrast media and chromopertubation during laparoscopy. Patency may also be confirmed by cannulation which can be performed by tactile method or under hysteroscopic, ultrasonic or fluoroscopic guidance⁽⁸⁾.

There may be discrepancies between the findings at HSG, laparoscopy and intraluminal endoscopy in the presence of peritubal adhesions or endometriosis. It is well known that a HSG is not entirely reliable and has poor conceordnace with endoscopic findings (7). Patency of the distal tube does not necessarily equate with normality of the mucosa and pathological lesions may be missed if more accurate methods of tubal assessment were not employed.

Until recently there was no endoscopic technique available for examining the tubal mucosa and it had to be assumed that normal findings at HSG and laparoscopy equated with a normal tubal patency and anatomy. Close examination of the fimbrial mucosa at the time of tubal microsurgery had been introduced already using micro biopsies, the operating microscope or an endoscope (9).

Evaluation of the pelvis in infertile women was classically performed first by HSG, completed by diagnostic laparoscopy in cases of abnormal HSG findings or when unexplained infertility is suspected, before referring the patient to in vitro fertilization (IVF). However, if investigation is limited to HSG and laparoscopy alone, accurate assessment of the Fallopian tube can not be overstated (10).

Since the first report on the value of salpingoscopy at the time of tubal microsurgery, there had been an increasing interest in the salpingoscopic technique to detect intraluminal lesions which may be inversely correlated with pregnancy outcome⁽⁴⁾.

Salpingoscopy is the logical extension of laparoscopic surgery for the evaluation of the endosalpinx as it provides direct visualization of the internal tubal anatomy⁽⁶⁾.

The American Society of Reproductive Medicine recognized the importance of intraoperative salpingoscopy to visualize the entire length of the ampullary mucosa and proved that it has an important prognostic value ⁽⁷⁾.

Table I: Laparoscopic findings.

Laparoscopy finding	No. of tubes	%
Peritubal adhesions	8	13.56
Pelvic endometriosis	6	10.18
* Delayed spill of dye	12	20.33
Others (PCO)	9	15.25
Normal tubes	24	40.68

^{*} N.B. Delayed spill of the dye means positive methylene blue test with patent tube but the spill of the dye was delayed. So, these tubes are considered normal as regards statistical analysis however, this laparoscopic finding could not be by - passed as it pertains good relation to fertility outcome.

Table II: Salpingoscopic findings.

Laparoscopy finding	No. of tubes	%
Adhesions between major folds (Grade III lesion)	6	10.2
Flattening and separation of folds (Grade II lesion)	2	3.3
(Grade II and III lesions)	3	5.1
Grades IV and V lesions	00	00
Normal tube	48	81.3

Table III: Comparison between Hysterosalpingography and salpingoscopy.

Normal tube by HSG		Normal tube by salpingoscopy	
No.	%	No.	%
59	100%	48	81.3%

Table IV: Comparison between laparoscopic and salpingoscopy findings.

Tubal abnormalities detected by laparoscopy ($n = 30$)		•	Salpingoscopic evaluation (n=30)	
No	%	Laparoscopic findings		
4	13.3	Pelvic adhesions	All tubal mucosa were free by salpingoscopy.	
6	20	Delayed spill of dye	Filmy adhesions or 11 mucous in the lumen.	
3	10	Pelvic endometriosis	all tubal mucosa were free by salpingoscopy.	

From table (IV) it is evident that while laparoscopy was superior in detecting both pelvic and peritubal abnormalities, salpingoscopy was superior in detecting endotubal abnormalities.

Table V: Shows operative findings & management of all patients in the study.

Pt.	Laparoscopic findings	Salpingoscopic findings	Management	Outcome
1	Bilateral delayed spill of	Grade III bilateral lesion	Intraluminal adhesiolysis	Delivery of full term
	the dye with PCO	(Thin adhesions between	by the leading edge of the	living O
		major folds)	salpingoscope	
4	Minimal pelvic adhesions	NAD	Adhesiolysis	Unknown
6	Pelvic adhesion	NAD	Adhesiolysis with Rt.	Delivery of full term
	(Perforated appendix)		fimbriostomy	living of
8	Endometriosis (stage II)	NAD	Adhesiolysis	Expectant follow up
9	Bilateral PCO	11 viscid mucous	Adhesiolysis	Expectant follow up
10	Patent both tubes; delayed	11 viscid mucous	Hysteroscopic wash of the	Delivery of full term
	spill from fimbriae	secretion (inspissated)	mucous	living of
11	Bilateral PCO + Normal	NAD	Nothing	Expectant follow up
	tubes			
12	NAD	Grade III (Agglutination +	Rt. tubal cannulation &	Delivery of full term
		adhesion bet. Rt. folds)	selective chromotubation	líving♀
13	Rt. peritubal adhesion	NAD	Adhesiolysis	Unknown
	(previous appendectomy)	[
15	NAD	↑↑ inspissated mucous	Hysteroscopical wash of	Delivery of full term
		inside both tubes	the mucous	living Q
16	Bilateral PCO + Normal	NAD	Nothing	Unknown
	tubes	(ا	
17	Bilateral peritubal	NAD	Adhesiolysis	Pregnancy ended by
	adhesion. (previous	}	}	abortion at 18 weeks
	appendectomy)			
18	Endometriosis (stage III)	NAD	Adhesiolysis	Unknown
19	Delayed spill of Rt. tube	Grade II & III lesions	Intraluminal adhesiolysis	Pregnancy ended by
	(Lt. tube absent after	(adhesions on major folds	by the leading edge of the	abortion at 12 weeks
	ectopic tubal pregnancy)	of Rt. tube)	salpingoscope	}
20	Delayed spill of dye from	Grade III (Bilateral fine	Fine dissection of	Delivery of full term
Ï	both fimbriae	filmy focal adhesions)	intraluminal adhesions	living Q
21	NAD	Grade II & III lesions +	Fine dissection of	Delivery of full term
ĺ		thin adhesion (Bilateral)	intraluminal adhesions	living o
22	Endometriosis (stage II)	NAD	Cauterzation of the	Delivery of full term
			endometriotic spots	living Q
24	Bilateral PCO	NAD	Nothing	Delivery of full term
	Normal tubes	}		living Q
26	Delayed spill of dye from	↑↑ viscid mucous	Dilatation of both tubal	Expectant follow up
	both tubal fimbriae	(inspissated)	fimbriae	Dapoutum ronon up
27	No Abnormal Data	Bilateral Grade II	Dilatation of the tubal	Delivery of full term
~.	(NAD)	(flattening & separation of	fimbriae	living of
	(41/42)	folds)	(IIIIO[IUO	TO THE O
30	Delayed spil of dye from	TT mucous & debris	Lounge of the interlunciani	Dolivery of full 42-
JU .	•		Lavage of the intraluminal	<u>-</u>
	the tubes	inside the Lt. tube	mucous	living O

Cases No.2,3.5,7,14,23,26,28 and 29 had normal both laparoscopic and salpingoscopic findings. Among them 4 cases got pregnant one of them ended by abortion at 14 weeks and the other 3 ended by vaginal delivery of full term living babies. No complications were recorded whether intra or post operatively in all cases. NAD = No Abnormalities Detected.

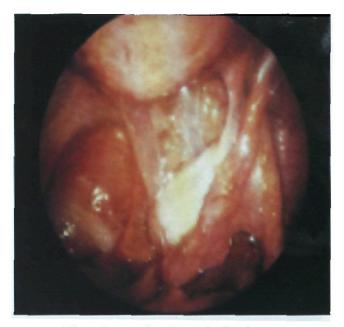

Fig. 1. Perovarian & tubal adhesions

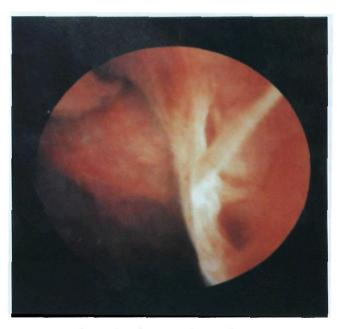

Fig. 2. Grade II Focal adhesions

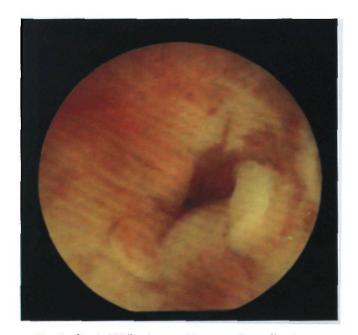

Fig. 3. Grade III Lesions with extensive adhesions

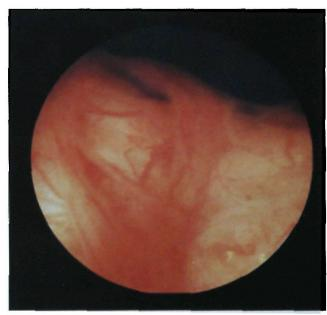

Fig. 4. Grade III Lesions with focal agglutination of mucosal folds

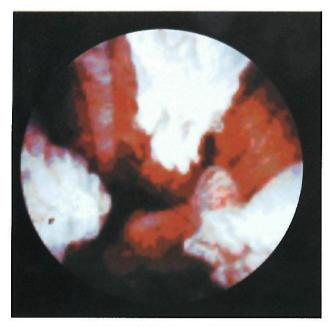

Fig. 5. Tubal ampulla

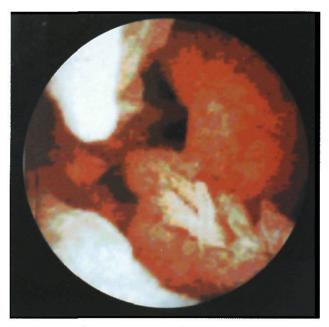

Fig. 6. Isthmico-ampullary junction

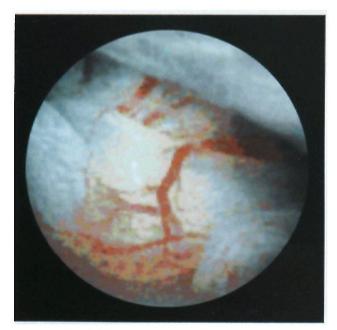

Fig. 7. Vascular pattern of major fold

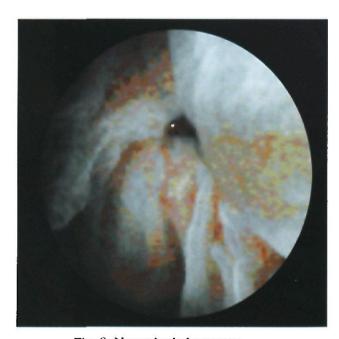

Fig. 8. Normal tubal mucotsa

Detailed examination of the mucosa of the distal segment of the fallopian tube has an important role in the investigation of infertility work up. The intact fold structure of the mucosa with its secretory and ciliated cells is essential for normal gamete-transport and fertilization⁽⁶⁾.

With salpingoscopy, using a simple classification system, a trained endoscopist can evaluate the sequelae of tubal inflammatory disease and their impact on fertility outcome nearly as efficiently as with mucosal microbiopsies and they can direct their patients accordingly either towards reconstructive (micro) surgery or towards medically assisted reproduction, one of the most difficult decisions in reproductive surgery today⁽¹¹⁾.

The present study showed that there is discrepancy between findings detected by HSG and those found by laparoscopy. Laparoscopy examination revealed that pelvic and peritubal abnormalities were also found in 13.56% of cases normal by HSG. These findings are similar to those previously reported by many authors (13,9 and 14). These studies reported that HSG is not a very accurate method to investigate tubal disease compared with the results obtained by laparoscopy which revealed abnormalities not detected by HSG as regards patency, peritubal and pelvic adhesions.

The present study showd that there is also discrepancy between salpingoscopic and salpingographic findings. Fifty five Fallopian tubes were considered to be normal by HSG; 11 of these tubes (18.6%) proved by salpingoscopy to have intratubal pathology.

These findings are in agreement with those reported by many other authors who reported the superiority of salpingoscopy over HSG in the assessment of tubal mucosa and stated that "HSG is not entirely reliable and has poor concordance with salpingoscopic findings since the latter is a direct visualization of the interior of the tube" (4,14,6,16 and 17)

The result of the current investigation demonstrated that there is also discrepancy between

findings at laparoscopy and those of salpingoscopy when both were done at the same setting. Tubal morphology at laparoscopy was defined as regular (normal morphology), convoluted (any kind of distortion or adhesions), or hydrosalpinx. Laparoscopic and salpingoscopic findings did not correlate. We found that 42 tubes (71.2%) were considered laparoscopically to be free of tubal pathology (methylene blue test positive on one or both sides). However, 6 of them (20 %) proved salpingoscopically to have intratubal pathology.

Our previous findings are similar to those previously reported by several authors who found marked mucosal damage at salpingoscopy in (18.7%), (21.2%) and (22%) of cases respectively which were considered taparoscopically to be free or had minimal pelvic adhesions (4,18 and 19).

On the contrary, Boweman and associates reported good correlation between intraluminal adhesions at salpingoscopy and pelvic adhesions found by Japaroscopic examination in 66.6% of cases (20).

This discrepancy may be explained by the fact that most cases included in their studies had extensive pelvic adhesions which may be a result of severe pelvic inflammatory disease causing extensive peritubal and endotubal adhesions. This can be also explained by the modification of salpingoscopy (which had been done since 1989) from a flexible fiberscope (used in their study) which does not allow direct visualization of the endosalpinx to the rigid salpingoscope (used in the present study) that allows detailed visualization of the endosalpinx with the possibility of magnification up to 80 times. The use of the rigid salpingoscope required modification of the technique and yielded clear and specific view of the endotubal mucosa. Again, this discreapancy can be explained by the small number of patients included int he present study (30 cases) compared with (200 cases) included in their study.

Our present study depicted that when tubal pathology was suspected by laparoscopy (in 23.73%), salpingoscopic evaluation revealed that 5.1% of these

tubes were free of intratubal pathology. These findings agree with that reported by some authors (21,22,23 and 24)

The current investigation revealed that the number of pregnancies among cases reported salpingoscopically normal (as shown in table V) was 17 cases (56.7% and the number of pregnancies among cases found to be abnormal salpingoscopically and treated it was 10 (33.3%). These abnormalities had Grades II and III intraluminal adhesions. This pregnancy rate is considered within the average range reported in previous studies (19,25 and 26).

Last but not the least, we conclude that both laparoscopy and salpingoscopy are complementary procedures and their combination should be a standardized part of the work up of investigation of the infertile patients, especially in cases of unexplained infertility.

REFERENCES

- Watrelot A, Hamilton J and Grudzinskas JG: Advances in the assessment of the uterus and fallopian tube function. In: Best Practice & Research Clinical Obstetrics & Gynecology. 2003: 17(2): 187-209.
- Wentz AC: Infertility. In: Jones HW, Wentz AC, Nurnett LS (eds.) Novak textbook of Gynecology, 11th edition, Williams and Wilkins, USA. 1988; p 531.
- 3. Wallach C: The infertile couple. In: Beek WW (ed.) Obstetrics and gynecology, 2nd edition, John Wiley an Sons, USA. 1989; p 140.
- Henry-Suchet J, Loffredo V. Tesquier L and Pez J: Endoscopy of the Fallopian tube (tuboscopy): Its prognostic value for tuboplasty. Acta Europ Fert. 1985; 16: 139-145.
- Gordon AG and Scudamore IW: Tubal endoscopy; In: Gordon AG, Hulka JF, Walker DM and Campana A (eds.): Practical training and Research in gynecologic endoscopy. London, Mosby-Wolfe, 2000.
- Brosens IA, Boeckx W, Delattin PH, and Puttemans P. Vasquez G: Salpingoscopy: a new preoperative diagnostic tool in tubal infertility. Br J Obst Gyn. 1987, 94: 768-773.
- 7. Burn CL: Principles of Midwifery. Longman, Hurst, Rees and Orme, London 1809; 131-132.
- 8. Ledeer KJ: Transcervical tubal cannulation and Salpingoscopy in the treatment of tubal infertility. Curr Opin Obstet Gynecol. 1993; 5(2): 240-244.
- Hulka J and Halme J: tubal disease. In: Infertility: A practical guide for the physician 3rd edition, edited by Hammond M.G. & Talbert M.L. Boston

- Blackwell scientific publications Oxford: London. Edinburgh, Melbourne, Paris, 1992; P: 122.
- Sulak PJ, Letterie GS and Coddington CC: Histology of proximal tubal occlusion (PTO). Fertil Steril. 1987; 48: 437-440.
- 11. Kerin JF, Williams DB, San Roman GA, Pearlstone AC, Grunfest WS and Surrey ES: Falloposcopic classification and treatment of Fallopian tube lumen disease. Fertil Sterl. 1992; 57: 731-741.
- Adelusi B, al-Nuaim L, Makanjuola D, Khashaggi T, Chowdhurry N Kngave D: Accuracy of HSG and laparoscopic hydrotupation in diagnosis of tubal patency. Fertil Steril. 1995; 63: 1016.
- Rice JP, London SN, Olive D:: Re-evaluation of hysterosalpingography in infertility investigation. Obst Gyn. 1986; 67: 718.
- Cornier E: L'ampulloscopie per-coelioscopie.
 Journal de Gynecologie, Obstetrique et Biologie de in Reproduction (Paris). 1985; 14: 459-466.
- Marana R., Muzii L, Rizzi M, Muscatello P, Dell'Acyuas and Mancuso S: Salpingoscopy in patients with contralateral ectopic rpregnancy. Fertil. Steril. 1991; 55: 838-840.
- 16. Shapiro BS, Diamond MP and De Chemey AH: Salpingoscopy: an adjunctive technique for evaluation of the fallopian tube. Fertile Steril. 1988; 49: 1076-1079.
- 17. Marana R and Quagliarello J: Microsurgery versus IVF- a review. Int J Fertil., 33: p 338, 1988.
- Dubuisson JB, Chapron C, Morice P, Aubriot FX, Foulot H and de Joliniere TB: Laparoscopic salpingostomy: fertility results according to the tubal mucosal appearance. Hum Reprod. 1994; 9: 334-339.
- 19. Puttemans PJ, Brosen IA, Delattin PH, Vasquez G and Boeckx W: Salpingoscopy versus hysterosalpingography in hydrasalpinges. Human Reprod. 1987; 2: 535-540.
- Boweman M and Cooke I: Comparison of fallopian tube intraluminal pathology as assessed by salpingoscopy with pelvic adhesion, Fertil Steril. 12996; 61: 464-469.
- Puttemans PJ, De Bruyne FD and Heylen SM: A decade of salpingoscopy. European J of Obt Gyn Reprod Biol. 1998; 81: 197-206.
- 22. Nezhat FR, Winer WK and Nezhat CR: Fibrioscopy and salpingoscopy in patients with minimal moderm pelvic endometriosis, Obst Gyn., 75: p 15, 1993.
- Vasquez G, Boeckx W and Brosens I: No correlation between peritubal and mucosal adhesions in hydrosalpinges. Fertil Steril; 1995(a); 64: 1032-1033.
- Vasquez G, Boeckx W and Brosens I: Prospective study of tubal mucosal lesions and fertility in hydrosalpinges. Hum Reprod. 1995(b); 10: 1075-1078.
- Heylen SM, Brosens IA and Putternans PJ: Clinical value and cumulative pregnancy rates following rigid salpingoscopy during laparoscopy for infertility. Hum Reprod. 1995; 10: 2913-2916.
- Surrey E: Microendoscopy of the human fallopian tube. Journal of the American Association of Gynecologic Laparoscopists; 2000; 6: 383-387.